

Original Article (Pages: 17878-17886)

Bowel Obstruction in Children; Ultrasound or Abdominal X-ray?

* Seyed Ali Alamdaran ¹, Mojgan Yazdanparast ¹, Fatemeh Dadelahi ¹, Arezo Mohtasham ¹, Vida Ganbari ¹, Ahmad Mohammadi pour ²

Abstract

Background: Early diagnosis of intestinal obstruction is critical for preventing subsequent complications. In this study, we compare the accuracy of plain abdominal X-ray and ultrasound imaging among children with intestinal obstruction, in terms of the diagnosis of obstruction and its underlying causes.

Methods: This analytical cross-sectional study was performed at Akbar Children's Hospital of Mashhad, Iran, in 2019-2021. Children with clinical manifestations of bowel obstruction underwent abdominal ultrasound examination and plain abdominal X-ray imaging, and the diagnostic findings were compared with the final definite diagnosis. Radiologic signs of obstruction were bubble signs in obstructions until the jejunum, and sausage-shaped air-filled bowel in obstructions of the rest of the bowel. The ultrasound signs were fluid-filled dilated loops, tubular or sausage-shaped dilated bowels, parallel valvulae conniventes (stack of coins), the to-and-fro motion, and the cause of the obstruction.

Results: Overall, 60 children with a mean age of 3.05 ± 0.87 years were studied. Post-operative adhesion was the most common cause of obstruction (28%). Plain radiography revealed a normal pattern in 15% of cases, bubble sign and/or decreased abdominal gas pattern in 15% of patients (high-level obstruction), and sausage-shaped pattern of low-level obstruction in 70% of cases, with 72% accuracy. The sonographic signs of bowel obstruction were seen in all patients, with 96.6% accuracy. The cause of obstruction could be determined in 91% of patients, with 91.6% accuracy.

Conclusion: Plain abdominal X-ray had a normal pattern in 15% of bowel obstructions while sonography revealed all obstructions with 91.6% accuracy. Therefore, ultrasound imaging can be used as the preferred imaging modality to diagnose gastrointestinal tract obstructions.

Key Words: Abdominal imaging techniques, abdominal ultrasonography, Abdominal x ray, bowel obstruction, bubble sign, Intestinal obstruction, Pediatrics, Sausage-shaped pattern, Ultrasound.

* Please cite this article as: Alamdaran SA, Yazdanparast M, Dadelahi F, Mohtasham A, Ganbari V, Mohammadi pour A. Bowel Obstruction in Children; Ultrasound or Abdominal X-ray? Int J Pediatr 2023; 11 (06):17878-17886. DOI: 10.22038/ijp.2023.70897.5210

Seyed Ali Alamdaran, Radiology department, Faculty of Medicine, Mashhad University of Medical Sciences, Mashhad, Iran. Email: alamdarana@mums.ac.ir

Received date: Feb.23,2023; Accepted date:May.21,2023

¹ Radiology department, Faculty of Medicine, Mashhad University of Medical Sciences, Mashhad, Iran.

² Pediatric surgery department, Faculty of Medicine, Mashhad University of Medical Sciences, Mashhad, Iran.

^{*}Corresponding Author:

1- INTRODUCTION

Intestinal obstruction is a common emergency condition among patients admitted for pediatric surgery, accounting for 15% of acute abdominal pathologies in intestinal causes of children. The obstruction differ according to age, sex, geographical area, nutrition, and genetics. Some of the most frequent causes include inguinal hernia, intussusception, adhesion, bowel atresia, Hirschsprung's disease, complicated appendicitis, meconium ileus, complicated Meckel's diverticulum. duodenal hematoma, intestinal duplication, closed loop obstruction, etc. (1, 2). Early diagnosis essential to subsequent complications and reduce the morbidity and mortality caused by an intestinal obstruction (2). For example, as opposed to adults who can tolerate hernias for years, hernia in children can lead to strangulation and eventually necrosis of the hernia (1, 3).

Accurate diagnosis and recognition of the underlying etiology of obstruction is challenging, particularly in children (3, 4). Imaging advances have revolutionarily changed the diagnosis and management of bowel obstruction over the past two decades (5). Due to the growing use of advanced abdominal imaging techniques in recent years, most of the cases with obstruction can be diagnosed and treated by non-surgical or laparoscopic methods (6, 7). The introduction of non-surgical treatments such reduction as intussusception, hydrostatic treatment of meconium ileus and meconium plaque syndrome, and conservative treatment of Adhesions increase the importance of accurately diagnosing the etiology of obstruction (11, 12).

Imaging is the first step in the para-clinical diagnosis of bowel obstruction. Abdominal radiography has been reported as a suitable imaging method for early diagnosis of this condition considering its accessibility, applicability, and low cost. However, it

has a low sensitivity in the diagnosis of the underlying etiology for intestinal obstructions (8). Ultrasonographic examination also faces limitations since it cannot provide sufficient information in the presence of gas in the bowel lumen. However, the application of abdominal ultrasonography has significantly increased the rate of timely diagnosis (7).

new Although techniques such as Computed Tomography (CT) and Magnetic Resonance Imaging (MRI) have provided good diagnostic accuracy, ultrasonography and abdominal radiography are still considered the first steps in the diagnosis of bowel obstruction (9, 10). Therefore, in the present study, we aimed to evaluate the accuracy of plain abdominal X-ray and ultrasonography to diagnose intestinal obstruction and detect its underlying causes in children.

2- MATERIALS AND METHODS

2-1. Design and Participants

This prospective cross-sectional study was performed in the radiology and surgery departments of Akbar Children's Hospital of Mashhad, Iran, from 2019 to 2021. Sixty children aged 2 days to 14 years, referred to the radiology department with clinical manifestations of bowel obstruction, were enrolled in the study. Patients with intussusception, esophageal atresia, inguinal hernia, and imperforate anus were excluded, given the different course of diagnosis required for these with Cases incomplete conditions. documentation of medical records were also excluded from the study. Ultimately, 48 subjects underwent abdominal plain Xray imaging.

2-2. Procedure

The X-ray images were assessed by an expert radiologist for the presence of the following views/signs: honeycomb pattern, decreased abdominal gas, and gasless abdomen, presence of gas in the rectum,

longitudinal or sausage-shaped dilated bowel loops, and bubble-shaped loops.

Complete abdominal sonography was done using 5-12 MHz multi-frequency probes (Voluson E6, Samsung WS80, and Esaote Class C ultrasound machine). The targeted ultrasound examination of bowels was performed by an expert pediatric radiologist focusing on the cause and level obstruction. Graded compression sonography started from the collapsed loops toward the distended bowel to determine the location and cause of the obstruction. The ultrasound scans were

done assessing for the presence of the following views/signs: fluid-filled dilated loops, collapsed loops, the transition point the dilated proximal between collapsed distal loops, tubular or sausageshaped dilatation of bowels, valvulae conniventes (stack of coins view), to-andfro motion of the bowel contents, and the cause of the obstruction at the transition (Fig. 1). Other nonspecific ultrasound signs are peritoneal free fluid, bowel wall thickening, and intra-mural gas.

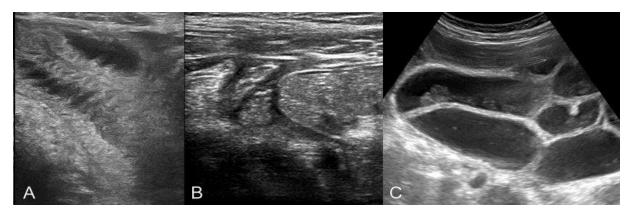

Fig. 1: The sonographic sign of bowel obstruction: A) Visibility of valvulae conniventes as a stack of coin. B) Transit point of obstruction as dilatation and collapse of affected loop due to adhesion. C) Fluid-filled and sausage-shaped dilatation of loops.

After the radiological assessment of bowel obstruction, the patients underwent appropriate medical or surgical procedures such as contrast study, observation, or surgical treatment. Then, they were followed until a final definite diagnosis was made for them. The results of the paraclinical tests were compared with the final postoperative diagnosis.

Data analysis was performed using Statistical Package for the Social Sciences (SPSS; version 16.0 for Windows; IBM Statistics, Chicago, IL, United States). All statistical tests were performed considering P < 0.05 as statistically significant.

3- RESULTS

In the current study, 60 cases with bowel obstruction were studied. The subjects had a mean age of 3.05 ± 0.87 years (2 days to 14 years). **Table 1** shows the causes and frequency of bowel obstruction in the participants. Postoperative adhesion with 17 cases (28%) was the most common cause of obstruction in the present study, followed by intestinal atresia (n=10, 16.6%).

3-1. Radiography

Plain radiography revealed a normal pattern (usually honey comb) in 7 cases (15%), while 7 (15%) had the bubble sign and/or decreased abdominal gas with high-

level obstructions (**Table 2**). A Sausage-shaped pattern of low-level obstructions was seen in 34 cases (70 %). Overall, 85% of our patients had abnormal radiographic findings to diagnose obstruction. Among

those 7 (15%) patients with normal abdominal gas pattern, partial obstructions due to adhesion and HPS were the corresponding etiologies for obstruction.

Table-1: The frequency of different causes of bowel obstruction among the subjects

Final diagnosis	N (%)	Mean age (month)	
Post-operative Adhesion	18 (30)	84	
Bowel atresia	10 (17)	<1	
Meconium ileus	5 (8)	<1	
hirschsprung's disease	3 (5)	2	
Appendicular phlegmon	3 (5)	50	
Meckel's diverticulum	3 (5)	6	
Duodenum web	2 (3)	1	
HPS	2 (3)	<1	
Annular pancreas	1(1.7)	<1	
Bezoar	1(1.7)	72	
Immune deficiency	1(1.7)	120	
Crohn	1(1.7)	96	
Malrotation and Midgut volvulus	1(1.7)	<1	
Duplication	1(1.7)	24	
Small left colon syndrome	1(1.7)	<1	
Typhlitis	1(1.7)	108	
perforation	1(1.7)	72	
Stricture (post NEC)	1(1.7)	1	
Pseudo-obstruction	4 (7)	48	
Total	60 (100)	36	

HPS: Hypertrophic Pyloric Stenosis. NEC: Necrotizing Enterocolitis

Table-2: Diagnostic findings in the plain radiography of patients

Final diagnosis	Radiographic Diagnosis	Radiographic pattern	Normal rectal Gas	
Tillal diagnosis	(N., Percent)	(N., Percent)	(N., Percent)	
Adhesion, HPS	Normal	Honeycomb	4	
	(7, 15%)	(7, 15%)	(8%)	
Up to proximal	High-level obstruction	Bubble sign	1	
part of jejunum	(7, 15%)	(7, 15%)	(2%)	
From mid-jejunum	Low-level obstruction	Sausage	7	
to the anal canal	(34, 70%)	(34, 70%)	(14%)	

HPS: Hypertrophic Pyloric Stenosis

Regarding rectal gas, plain radiography showed that 24 cases (52%) had no gas in the rectum, 11 cases (24%) had reduced gas, and 11 (24%) had normal gas pattern.

Therefore, abnormal rectal gas as decreased or absent was observed in 35 patients (76%).

The bubble sign was found in the obstruction of the gastric outlet, duodenum, and the beginning of the jejunum, while the sausage-shaped pattern was seen in obstructions occurring in the rest of the jejunum, ileum, and colon. The radiographic signs were non-specific for diagnosing the cause of the obstruction.

3-2. Sonography

Table 3 shows the frequency of the cases diagnosed for each modality and the final

diagnosis of the patients. Some or all of the sonographic patterns of obstruction, including fluid-filled dilatation of loops, collapsed loops, the transit point, tubular or sausage-shaped dilatation, to-and-fro motion of the bowel contents, and valvulae conniventes (stack of coins) were seen in all patients with 96.6% accuracy. The level and cause of obstruction (specific diagnostic sign for the cause obstruction) were found in 85% of patients (51 out of 60) with 91.6% accuracy.

Table-3: Results of plain abdominal X-ray and abdominal ultrasound examination for the diagnosis of obstruction and its causes

Imaging modelity	Ciona	Final diagnosis of patients		
Imaging modality	Signs	Obstruction	Ileus	
Plain abdominal X- ray	Presence of radiological signs of obstruction	33	1	
	lack of radiological signs of obstruction	13	3	
Ultrasound	Presence of ultrasound signs of obstruction	56	2	
	lack of ultrasound signs of obstruction	0	2	
	Ability of ultrasound to diagnose the cause of obstruction	51	0	
	Inability of ultrasound to diagnose the cause of obstruction	5	4	

A comparison of diagnostic indices between plain abdominal X-ray and sonography is shown in **Table 4**. As can be seen, sonography was more sensitive and specific than plain X-ray in the diagnosis of obstruction and was performed effectively in detecting the cause of obstruction.

Table-4: Comparison of sensitivity, specificity, and accuracy between plain abdominal X-ray and ultrasound imaging

Purpose -	Plain abdominal X-ray		Ultrasound imaging			
	Sensitivity	Specificity	Accuracy	Sensitivity	Specificity	Accuracy
Presence of obstruction	71.7%	75%	72%	100%	50%	96.6%
Cause of obstruction	-	-	-	91%	100%	91.6%

4- DISCUSSION

Intestinal obstruction in children is one of the common conditions leading to abdominal surgery. This condition can arise in the first years of life as a complication of congenital malformations and can, in turn, cause life-threatening complications such as midgut volvulus or perforation. Therefore, early diagnosis followed by timely treatment of the complications and underlying causes is of vital importance (1, 2, 11).

Intestinal obstruction manifests a wide range of clinical signs and symptoms, ranging from an asymptomatic and silent development to severe volvulus leading to life-threatening consequences (3). Nevertheless, some conditions such as ileus might mimic intestinal obstruction by presenting similar signs and symptoms. Such conditions should be ruled out cautiously to render accurate diagnoses and prescribe further treatment (4). For the conditions such as intussusceptions and meconium ileus, non-surgical treatments are very effective (12, 13). On this basis, the main concern in patients presenting with signs and symptoms of intestinal timely and obstruction is accurate diagnosis using an appropriate imaging modality (5–7).

Today, imaging modalities such as abdominal radiography and ultrasonography play a significant role in the diagnosis of intestinal obstructions and selection of the best course of treatment (8). The present study aimed to determine the prevalence and etiology of intestinal obstruction in children and to compare the diagnostic value of ultrasonography and radiography in these patients.

In spite of being common underlying causes of intestinal obstruction, considering the difference in diagnostic or therapeutic approaches, intussusception, esophageal atresia, inguinal hernia, and imperforate anus were excluded from this

study. Nikavar reported Hirschsprung's disease, invagination, and imperforate anus as the most common causes of intestinal obstruction with relatively equal prevalence (14). Ahmadi et al. stated anorectal malformations and intestinal atresia as the most common causes of obstruction (15). Apart from these excluded cases, we found tissue adhesion to be the leading underlying cause, which is in line with the results reported by Asefa (16). In ultrasound images, adhesion is identified as fixation of loops at the transition point by one or more hypoechoic bands due to fibrinous exudate, and/or by the echogenic band due to fixed omentum or mesentery. Change of diameter and inverted rectosigmoid ratio in the fluidfilled colon of infants can easily be seen in ultrasound images of patients Hirschsprung's disease. Sonographic signs of meconium ileus are hypoechoic tubular beaded intraluminal inspissed meconium within the terminal ileum and floating air bubbles within the fluids in the proximal dilated loops (17) (Fig. 2).

Jun et al. reviewed and compared radiography and Computed Tomography scan for the diagnosis (CT) gastrointestinal obstruction. They found that although radiography is considered a cheaper and highly accessible first step, it should not be regarded as the sole diagnostic criteria due to its limitation to recognize the exact location and severity of the obstruction and the underlying pathology. The researchers concluded that CT scan is the preferred modality for the diagnosis of gastrointestinal obstructions (18). Similarly, our results showed that abdominal X-ray detected the obstructions in 71.7% of the patients with 72% accuracy, which was notably lower compared to ultrasonography and CT The radiographic features intestinal obstruction were sausage-shaped loops or bubble patterns with or without the presence of gas in the rectum. About

15% our patients had normal radiographic findings (72% accuracy), while ultrasound could detect obstructions with 96.6% accuracy and 96.6% their underlying cause with accuracy. These results show a higher accuracy of ultrasound than abdominal radiography in diagnosing bowel obstruction, and especially partial types. In addition, unlike plain abdominal X-rays, ultrasound scans were able to detect the cause of obstruction.

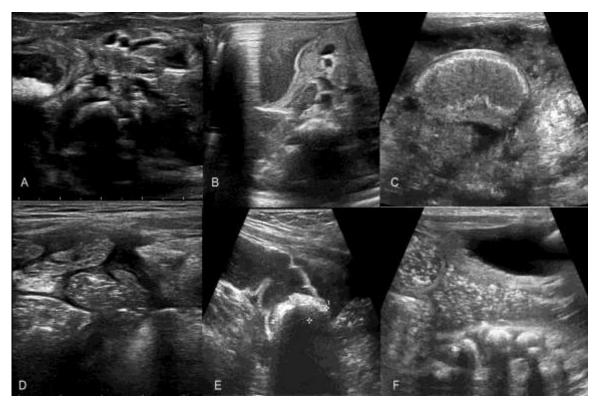

Fig. 2: The sonographic signs in some causes of bowel obstruction: A) duodenal web as septa in the transit point. B) Dilatation of duodenum with claw sign of pancreas in the annular pancreas case. C) Hypoechoic tubular intra-luminal inspissated meconium within the terminal ileum of the meconium ileus and the floating air bubbles within the fluids on the proximal dilated loops. D) Adhesion is presented as the fixation of loops by some of the enveloping hypoechoic bands in the transient point. E) Intraluminal echogenic mass in the bezoar case.

F) Inverted rectosigmoid ratio in Hirschsprung's disease.

A study by Silva et al. reported that in patients with the clinical presentation of obstruction, the presence of gas in the intestinal lumen obscures the ultrasonographic view and might lead to lower sensitivity in the diagnosis of obstruction (19).In contrast, ultrasonography showed a more acceptable diagnostic value for intestinal obstruction in our study, as well as helping in the

detection of the underlying causes of obstruction.

The increased use of ultrasonography in the initial assessment of intestinal obstruction is stated in some publications (9). In the study by Galeet al., abdominal ultrasonography had high sensitivity and acceptable availability and applicability in the diagnosis of intestinal obstruction (20). Their findings were in agreement with the results of Mwango et al. which introduced

ultrasonography as a reference modality in the diagnosis of intestinal obstruction due to its significant features, including high sensitivity, noninvasiveness, and nonionizing nature (9).

Until now, ultrasound imaging has been presented as the first imaging modality in diagnosing abdominal pathologies, except for intestinal tract obstructions where its application is limited by the presence of gas in the bowels, while plain X-ray radiography has been recommended (10). Our results showed that ultrasound examination is an accurate diagnostic test in small bowel obstructions. If available, this modality can be the first step in the diagnosis of all abdominal pathologies gastrointestinal including obstructions. However, plain radiography and other X-ray modalities have a unique role, especially in the suspicion of obstruction complications such as perforation and in cases where the ultrasound findings are non-diagnostic. compression sonography Graded the examination from starting the collapsed loops toward the distended bowel can contribute to better visualization of the location and detection of the cause of obstruction.

4-1. Limitations of the study

We recognize some limitations in this study. First, our sample size was small. Another limitation was our available sampling method and having the results only from one center. It is thus advisable to investigate more patients in future studies.

5- CONCLUSION

According to the results of plain abdominal x-ray, in this study, the bubble sign was found in the obstruction of the gastric outlet, duodenum, and the proximal of the jejunum. And the sausage-shaped pattern was seen in obstructions occurring in the rest of the jejunum, ileum, and colon. The partial obstructions may be

missed on the abdominal radiography, while ultrasound could detect all obstructions with 96.6% accuracy and their underlying cause with 96.6% accuracy. If available, ultrasound imaging can be used as the first-line imaging modality in the diagnosis of bowel obstructions.

6- ETHICAL CONSIDERATIONS

The Ethics Committee of Mashhad University of Medical Sciences approved this study with the approval code of IR.MUMS.fm.REC.1396.282.

7- CONfICTS OF INTEREST

None.

8- REFERENCES

- 1. Alamdaran SA, Taherinezhad M, Feyzi A. Terminal Ileum and Mesenteric Vessels; Two Fundamental Gateways for Ultrasound Examination in Children with Acute Abdomen: A Review. Int J Pediatr 2021; 9(8): 14183-195. DOI: 10.22038/IJP.2021.56021.4407.
- 2. Brillantino, E. Rossi, D. Baldari, Minelli R, Bignardi E, Paviglianiti G, Restivo G, Cangemi MA, Zeccolini R, Zeccolini M. Duodenal hematoma in pediatric age: a rare case report (2020) Journal of Ultrasound. DOI: 10. 1007/s40477-020-00545-9.
- 3. Miller G, Boman J, Shrier I, Gordon PH. Etiology of small bowel obstruction. Am J Surg. 2000; 180(1):33–6.
- 4. Chirdan LB, Uba AF, Pam SD. Intestinal atresia: management problems in a developing country. Pediatr Surg Int. 2004; 20(11):834–7.
- 5. Geng WZ, Fuller M, Osborne B, Thoirs K. The value of the erect abdominal radiograph for the diagnosis of mechanical bowel obstruction and paralytic ileus in adults presenting with acute abdominal pain. J Med Radiat Sci. 2018; 65(4):259–66.

- 6. Guttman J, Stone MB, Kimberly HH, Rempell JS. Point-of-care ultrasonography for the diagnosis of small bowel obstruction in the emergency department. Can J Emerg Med. 2015; 17(2):206–9.
- 7. Paulson EK, Thompson WM. Review of small-bowel obstruction: the diagnosis and when to worry. Radiology. 2015; 275(2):332–42.
- 8. Gottlieb M, Peksa GD, Pandurangadu AV, Nakitende D, Takhar S, Seethala RR. Utilization of ultrasound for the evaluation of small bowel obstruction: a systematic review and meta-analysis. Am J Emerg Med. 2018; 36(2):234–42.
- 9. Mwango GN, Salim SI, Wambugu MN, Aywak AA. Role of abdominal ultrasound imaging in evaluation of children with suspected upper gastrointestinal disease. East Afr Med J. 2012; 89(8):250–7.
- 10. Sarma VP, Menon SS. The approach to a neonate with suspected intestinal obstruction: the pediatric surgical perspective. Int Surg J. 2019; 6(11):4198–202.
- 11. Alamdaran SA, Mahdavi Rashed M, and Rahimzadeh Arimand S. Mesenteric Vessel Abnormalities Detected With Sonography: A Possible Gateway to Early Diagnosis of Various the Gastrointestinal Anomalies. Journal of Diagnostic Medical Sonography 2021, Vol. 37(1) 32–39 © The Author(s) 2020 Article guidelines: reuse sagepub.com/journals-permissions 10.1177/8756479320961076
- 12. Alamdaran SA, Zandi B, Sadeghipor S, Esfandiari H. Ultrasound-guided hydrostatic reduction of childhood intussusceptions using water enema. Iran J Med Sci. 2006; 31(4).
- 13. Alamdaran SA, Mohamadipour A, Joodi M, Shojaeean R, Khademi G, Jafari SA, Ataee A, Davoudi Y, Sadat H, Mogadam A, Nazarzadeh R. Ultrasoundguided Hydrostatic (Hydrocolonic)

- Treatment of Meconium Ileus: A Preliminary Report. Int J Pediatr. 2018; 6(8):8111–8.
- 14. Nickavar A. Intestinal obstruction among Iranian children. Iran J Nurs. 2008; 21(54):85–91.
- 15. Ahmadi J, Kalantari M, Nahvi H, Ashjaei B, Ebrahim Sar, Joudi M, et al. A survey of etiology of intestinal obstruction in a pediatric surgery center in Tehran. 2005.
- 16. Asefa Z. Pattern of acute abdomen in Yirgalem Hospital, southern Ethiopia. Ethiop Med J. 2000; 38(4):227–35.
- 17. Alamdaran SA, Davoudi Y, Ahmadi S, Khademi GR, Ataei A. Is Meconium Obstruction Distinguishable from Intestinal Obstruction through Ultrasound? Iran J Neonatol IJN. 2019; 10(1):72–7.
- 18. Jun L, ChangYi S. Diagnostic value of plain and contrast radiography, and multislice computed tomography in diagnosing intestinal obstruction in different locations. Indian J Surg. 2015; 77(3):1248–51.
- 19. Silva AC, Pimenta M, Guimaraes LS. Small bowel obstruction: what to look for. Radiographics. 2009; 29(2):423–39.
- 20. Gale HI, Gee MS, Westra SJ, Nimkin K. Abdominal ultrasonography of the pediatric gastrointestinal tract. World J Radiol. 2016; 8(7):656.