

Bilateral Spontaneous Hemothorax with PNET : a Case Report and Review

*Ali Ghassemi¹, Bijan Keikhaei²

Abstract:

Introduction:

Primitive neuroectodermal tumours (PNET) are malignant—small cells neoplasm mainly occurring in children but can occur at any age. Extensive bleeding into the pleural cavity is rare in children. Hemothorax would be compatible with a variety of congenital anomalies including sequestration, patent ductus artreiosus, and pulmonary arteriovenous malformation.

Case Report:

A 2.5-year old girl who was known a case of PNET with dyspnea and tachypnea referred to our hospital. The chest X-ray revealed bilateral opacity. After consulting the general surgeon, the bilateral chest-tubes inserted and 200cc blood drained.

Discussion:

The diagnosis of a hemothorax can be made only by thoracentesis. The symptomatology of the peripheral primitive neuroectodermal tumors is related to size and their location.

We did not find any residue of cancer as a cause of hemothorax, and the hemothorax was not related to side effects of chemotherapy, infection and trauma. Therefore, PNET should be included as a cause of children hemothorax.

Keywords: Bilateral Spontaneous, Hemothorax, PNET.

Introduction

Peripheral primitive neuroectodermal tumors (pPNETs) are a group of highly

*Corresponding Author:

Dr. Ali Ghassemi, Assistant Professor of Pediatric Hematology & Oncology, Faculty of Medicine, Dr. Sheikh Hospital, Mashhad University of Medical Sciences, Mashhad, Iran.

E-mail: Ghasemial@mums.ac.ir.

Tel: 0511-7273943

Received: Jan 15, 2014; Accepted: Mar 10, 2014

cellular primitive round cell neoplasm's which occur extracranially in soft tissues and bones and are derived from embryonal neural crest cells. Askin tumours are malignant cell tumors of neuroepithelial origin appearing in the soft tissues of chest wall, occasionally in bone or rarely in the periphery of the lung (1).

¹Assistant Professor of Hematology and Oncology, Mashhad University of Medical Sciences, Mashhad, Iran.

²Associate Professor of Hematology and Oncology, Jondishapour University of Medical Sciences, Research Center for Thalassemia and Hemoglobinopathy, Ahvaz, Iran.

Case Report

A 2.5-year old girl who was known case of PNET referred to our hospital with dyspnea and tachypnea.

In physical examination, she had pallor appearance, pulse rate was 130/minutes and BP was 90/60 mm Hg. We decided to start chemotherapy regime. The chest X-ray revealed bilateral opacity (fig.1). After consulting with general surgeon, the bilateral chest-tubes were inserted and 200cc blood was drained. The hemoglobin was 4. 6gr/dl and platelet count 259000 cell/ μ l, PT: 12 and PTT: 25 sec.

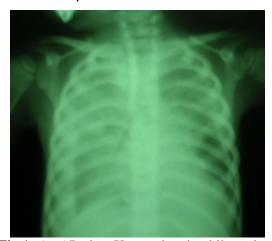

Fig 1: An AP view X- ray showing bilateral pleural effusion

In the plural tap, total cell count was 2110 cell/ml, neut:7, lymph:8, RBC:2095, LDH: 1974, protein:5/2gr/dl GLU:40mg/dl and concomitant BS was 65 Cytopathology of pleural fluid did not show malignant cells. Hemotherapy with packed Red Blood cells transfusion was done. She remained in hospital and received conservative management with broad spectrum antibiotic. After a few days the chest-tubes were clamped and then removed. Our patient discharged with good condition. The patient had been diagnosed 9 months ago with symptoms such as fever, anorexia, weight loss, gait disturbance and limping.

In Para-clinical study and Magnetic resonance imaging (MRI) of spinal cord and

vertebra there was evidence of mass at postero lateral part of spinal canal which impressed cord at level T2 through T4 vertebral bodies (fig.2). The biopsy showed malignant round cell tumor compatible with primary nuroectodermal tumor (PNET) (fig.3) and immunohistochemistry was positive for mic2 (CD99) and chromogranin A.

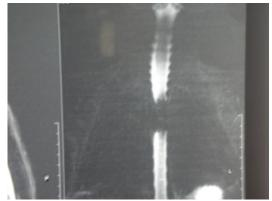

Fig 2: An MRI of spinal cord had evidence of mass at posterolateral

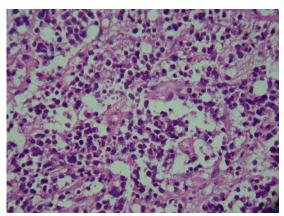

Fig 3: Pathology sample

Discussion

Ewing's family of tumors (EFTs) include Ewing's tumor of bone (ETB or Ewing's sarcoma of bone), extraosseous Ewing's (EOE), primitive neuroectodermal tumor (PNET peripheral primitive or neuroepithelioma). Askin's and tumor (PNET of the chest wall) (2). Studies using immunohistochemical markers, cytogenetics, molecular genetics, and tissue culture indicate that these tumors are derived from the same primordial stem cell (3,4). Hemothorax is a well-recognized sequel of chest trauma, ruptured aortic aneurysm, inadvertent vessel damage, pulmonary infarct, intrapulmonary arteriovenous fistula, neoplasm, etc (1).

The diagnosis of a hemothorax can be made only by thoracentesis (5). Inadequate removal of blood in extensive hemothorax may lead to substantial restrictive disease secondary to organization of fibrin (5). Primitive neuroectodermal tumors (PNET) are malignant small cells neoplasm mainly occurring in children but can occur at any age (6).

PNETs have a common histological appearance of densely cellular masses of uniform small oval or round cells (7).

The symptomatology of the peripheral primitive neuroectodermal pumors is related to size and their location (1).

In our case, the location of the tumor was in vertebra (T2-T4) and symptoms were gait disturbance, limping, and fever. Drugs that were used for chemotherapy in our patient were vincristine, actinomycin-D, cyclophosphamide, adriamycin, alternatively ifosfamide and etoposid. The adverse effect of hemothorax has not been reported drug references We did not find any residue of cancer as a cause of hemothorax, and the hemothorax was not related to side effects of infection and chemotherapy, trauma. Therefore, PNET should be included as a cause of children hemothorax.

References

- 1. Chana amir B& Hussein Altaf. Spontaneous hemothrax: report of two unique cases. Internal J of anesthiology 2005; 9(2): 137-132.
- 2. Pizzo P.A, Poplack D.G. Principles and practice of pediatric oncology 5th edition 2006, pp: 1002-27.
- 3. Ambros IM1, Ambros PF, Strehl S, Kovar H, Gadner H, Salzer-Kuntschik M. MIC2 is a specific marker for Ewing's sarcoma and peripheral primitive neuroectodermal tumors Evidence for a common histogenesis of Ewing's sarcoma and peripheral primitive neuroectodermal tumors from MIC2 expression and specific chromosome aberration. Cancer 1991 Apr 1;67(7):1886-93.
- 4. Delattre O, Zucman J, Melot T, Garau XS, Zucker JM, Lenoir GM, et al: The Ewing family of tumors-a subgroup of small-round-cell tumors defined by specific chimeric transcripts. N Engl J Med. 1994 Aug 4; 331 (5): 294-9.
- 5. Behrman RE, klieg man RM, jenson HB, nelson's textbook of pediatrics, 17th edition 2007, Philadelphia, pp. 1465-6.
- 6. kepes JJ, Morantz RA, Dorzab WE. Cerebellar meduloblastoma in 73 years old voman. Neurosurgery1987;21(1):81-3.
- 7. Horwich A: A multidisciplinary textbook of oncology first edition1995,pp403-5.
- 8. Sweetman SC. Martindale, the complete drug reference. 33rd edition 2002, pp579-527.
- 9. Ellsworth AJ, Witt DM, Daniel C, Lynn MO. Mosby's Medical Drug Reference 2006. Elsevier Mosby, 2006.